

Immunohistochemical localization of thyroid hormone nuclear receptors in human hair follicles and in vitro effect of L-triiodothyronine on cultured cells of hair follicles and skin

Mohammad Kamrul Ahsan, Yoshio Urano, Shoji Kato, Hajimu Oura and Seiji Arase
Department of Dermatology, The University of Tokushima School of Medicine, Tokushima, Japan

Summary: To investigate the cellular basis of the action of thyroid hormone on hair follicles, we studied the immunohistochemical localization of thyroid hormone receptors (TRs) in human scalp skin using a mouse monoclonal antibody, TR α 1 (C4) against TRs. Immunoreactive TRs were detected in the nuclei of the outer root sheath cells (ORSCs), dermal papilla cells (DPCs), fibrous sheath cells of hair follicles, hair arrector pili muscle cells and sebaceous gland cells. However, nuclei of hair matrix cells were not clearly stained with TR α 1 (C4). The epidermis showed positive nuclear staining by the antibody. Ductal and secretory portions of eccrine sweat glands were also stained with the antibody as we had expected. In the dermis, almost all the cell components including fibroblasts, vascular endothelial and smooth muscle cells, and Schwann cells were positively stained. Immunofluorescence also showed TRs expression in cultured ORSCs, DPCs, epidermal keratinocytes and dermal fibroblasts. L-triiodothyronine stimulated the proliferation and / or metabolism of all these four types of cells significantly, although there was variation at the rate of stimulation. Whereas, structurally similar, but metabolically inactive analog, reverse T₃ had no effect. These results demonstrate the presence of thyroid hormone nuclear receptors in human hair follicles. Furthermore, the presence of TRs in different cell types in the skin suggests numerous direct effects of thyroid hormone on this target tissue. *J. Med. Invest.* 44 : 179-184, 1998

Key Words: thyroid hormone, thyroid hormone receptor, hair follicle, dermal papilla cells

INTRODUCTION

Thyroid hormone (T₃) regulates growth, differentiation, and development of a variety of tissues. Hypothyroidism leads to dry, coarse, and brittle hairs that become increasingly thinner. Sparse scalp hair, loss of the outer third of the eyebrows, and diminished body hair are often seen in hypothyroidism (1). The relative proportions of telogen compared to anagen hairs in the scalp increase in patients with hair loss due to hypothyroidism, suggesting either prolonged telogen or premature catagen or both (2). This abnormality is corrected by the administration of thyroid hormone. Again in hyperthyroidism, scalp hair tends to be fine and soft. Altered texture and diffuse alopecia are also seen in hyperthyroidism (1). These observations indicate that the hormone has effects on both the hair cycle and growth of human hair. However, the mechanism by which the hormone regulates hair growth has not been elucidated.

There is general agreement that most of the biological

effects of thyroid hormones are mediated by an interaction of L-triiodothyronine (L-T₃) with thyroid hormone nuclear receptors (TRs) (3, 4). Therefore, the presence of TRs is of critical importance for the effects of thyroid hormones on hair follicles. Although the presence of TRs in human skin has been demonstrated by reverse transcription-polymerase chain reaction (RT-PCR) (5), little information is available about the expression of the receptors in hair follicles. In the present investigation, we have immunohistochemically examined TRs expression in human scalp skin, especially in hair follicles, and studied the exogenous effect of L-T₃ on the proliferation of different types of cultured cells obtained from hair follicles and skin in vitro.

MATERIALS AND METHODS

Specimens and cells

Skin samples were taken from seven patients without systemic disease undergoing dermatologic surgery at Tokushima University Hospital, Tokushima, Japan. All cell strains used in this study were primary cells and initiated in this laboratory as previously described (6, 7, 8). Dermal papilla cells (DPCs) and dermal fibroblasts (DFs) were cultured in Dulbecco's modified Eagle's medium

Received for publication December 8, 1997 ; accepted December 15, 1997.

¹ Address correspondence and reprint requests to Seiji Arase M.D., Ph.D., Department of Dermatology, The University of Tokushima School of Medicine, Kuramoto-cho, Tokushima 770-8503, Japan and Fax : +81-886-32-0434.

(DMEM) supplemented with 12% fetal calf serum, if not mentioned otherwise. Outer root sheath cells (ORSCs) and epidermal keratinocytes (EKs) were cultured in keratinocyte growth medium, K-GM (Kurabo Biomedical Business, Osaka, Japan), if not otherwise specified. Cells of 2 to 4 passages were used in this study.

Immunohistochemistry

The expression of TRs was immunohistochemically examined using a mouse monoclonal antibody, TR α 1 (C4) (Santa Cruz Biotechnology, Inc., Santa Cruz, CA, USA), raised against a peptide mapping within the carboxy terminus of the human thyroid receptor α 1. Seven scalp skin specimens obtained from different individuals were fixed in 10% neutralized formaldehyde and processed routinely to paraffin-embedded sections. After deparaffinization, tissue sections were treated with microwave for retrieval of an antigen as previously described (9). Sections were soaked in 10% milk for 10 min to block nonspecific binding of antibodies and then incubated with TR α 1 (C4) at a concentration of 5 μ g/ml for 90 min at room temperature in a humidified chamber. After washing with phosphate-buffered saline (PBS; 10 mM sodium phosphate, pH 7.5 and 0.15 M NaCl), they were treated successively with affinity-purified goat antibody against mouse IgG (5 μ g/ml) and avidin-biotin-peroxidase complexes of a Vectastain ABC kit (Vector Lab., Burlingame, CA, USA) as recommended by the manufacturer. Bound peroxidase complexes were visualized using a solution of 0.01% 3,3'-diaminobenzidine tetrahydrochloride, 10 mM imidazole, and 0.01% hydrogen peroxide in 0.1 M Tris-HCl (pH 7.2). As negative controls for the immunostaining, normal mouse IgG (5 μ g/ml) instead of TR α 1 (C4) and as positive controls for the immunostaining, human kidney obtained at autopsy, and rat kidney and pituitary gland taken from a male Sprague-Dawley rat were used (10, 11).

Immunofluorescence

Four types of cells (DPC, DF, ORSC, and EK) were plated at a density of 1 to 3 $\times 10^3$ cells/cm² onto Lab-Tek chamber glass slides (Nunc Inc., Naperville, IL, USA) and cultured for 48h. After washing with PBS, cells on the slides were fixed in 10% neutralized formaldehyde for 30 min at room temperature. Following microwave treatment, cells were treated with 0.05% Triton X-100 in PBS for 5 min and then washed with PBS three times. Cells were incubated with TR α 1 (C4) (5 μ g/ml) for 90 min at room temperature. After washing with PBS, fluorescein isothiocyanate-conjugated F(ab')₂ fragments of rabbit immunoglobulins to mouse immunoglobulins (Dakopatts A/S, Glostrup, Denmark) were applied at 1 : 20 dilution for 60 min at room temperature. The slides were then washed in PBS, mounted with Perma Fluor (Lipshaw/Immunon, Pittsburg, PA, USA), and observed through a Nikon fluorescence microscope (Nikon Instech Co., Tokyo, Japan). As negative controls for the immunostaining, normal mouse IgG (5 μ g/ml) instead of TR α 1 (C4) was used. Two strains were examined in each cell type.

L-T₃ bioassay on the cultured cells

Cells were seeded at a density of 5 $\times 10^3$ cells/well into Sumilon 96-well plastic plates (Sumitomo Bakelite Co., Tokyo, Japan) and cultured for 24 h in the media described above. Then, the culture media were changed to DMEM containing 1% fetal calf serum for DPCs and DFs, and a mixture of MCDB-153 medium (Sigma Chemical Co., St. Louis, MO, USA) and K-GM at 9 : 1 ratio for ORSCs and EKs. Both media were supplemented with or without L-T₃ (Sigma Chemical Co.) at concentrations ranging from 2 $\times 10^{-11}$ M to 2 $\times 10^{-7}$ M. Metabolically inactive hormone reverse T₃ (rT₃) (Sigma Chemical Co.) was used at a concentration of 2 $\times 10^{-9}$ M. Both L-T₃ and rT₃ were first dissolved in dimethylsulfoxide and then added in the medium (final concentrations of vehicle \leq 0.05%) as described by Hanley et al (12). Cells were cultured for 3 days in the test medium and then evaluated for cell proliferation by a colorimetric method (WST-1 assay) (8, 13). Eight wells of a Sumilon plate were prepared for each concentration. Three strains of each cell type were used and experiments were conducted at least three times with each strain. Statistical analyses were carried out using Student's t-test, and P<0.05 was considered to be significant.

RESULTS

Tissues from kidney and pituitary gland had previously been demonstrated to express nuclear TRs (10, 11). To confirm sensitivity and specificity of TR α 1 (C4) in immunohistochemical analysis, therefore, we examined paraffin sections of human and rat kidneys, and rat pituitary gland for reactivities of the antibody with nuclei. Initial experiments using sections untreated with microwave resulted in failure to detect nuclear staining in the tissues. However, when sections were treated with microwave, the antibody clearly reacted with nuclei of the tissues tested (Fig.1 A) compared with the negative controls (Fig.1 B), although cytoplasmic staining was occasionally observed. This indicated that TR α 1 (C4) could be useful for immunohistochemical detection of TRs.

In scalp skin specimens, TR α 1 (C4) clearly reacted with nuclei of epidermal keratinocytes in all layers up to stratum granulosum (Fig.1 C). In hair follicles, nuclear TRs were detected in dermal papilla cells in the hair bulb (Fig.2). In hair matrix cells, we failed to detect nuclear staining although cytoplasmic staining was observed (Fig.2). The nuclei of ORSCs were strongly stained (Fig.3) and those of fibrous sheath cells were also positively stained with the antibody (Fig.3). Staining intensity of DPCs appeared to be slightly weaker than that of ORSCs, although quantitative analysis was not performed. In the dermal area, immunoreactive TRs were located in the nuclei of fibroblasts, hair arrector smooth muscle cells, sebaceous gland cells (Fig.4), and ductal and secretory portions of eccrine sweat glands (Fig.3). TRs were also found in both the endothelial and smooth muscle cells of blood vessels and Schwann cells (Fig.5).

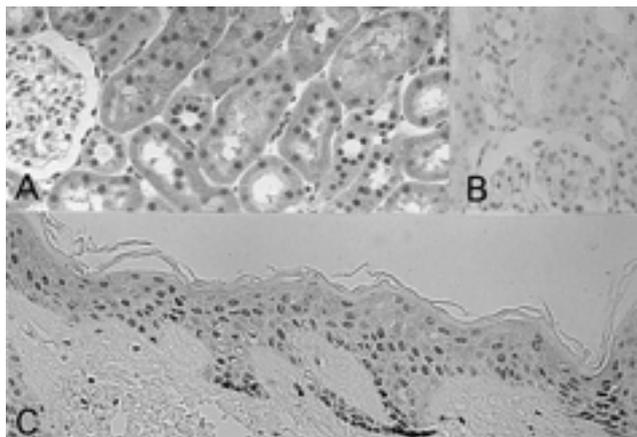

Fig.1. Immunohistochemical staining of rat kidney tissue (A), epidermis of scalp skin (C) using a monoclonal antibody TR α 1 (C4), and negative control of rat kidney tissue (B) using normal mouse IgG instead of TR α 1 (C4). Paraffin-embedded sections were immunohistochemically stained as described in Materials and Methods. TR α 1 (C4) reacted with nuclei of the rat kidney tubules. In the epidermis, intense nuclear staining was found in all layers up to stratum granulosum (x 60).

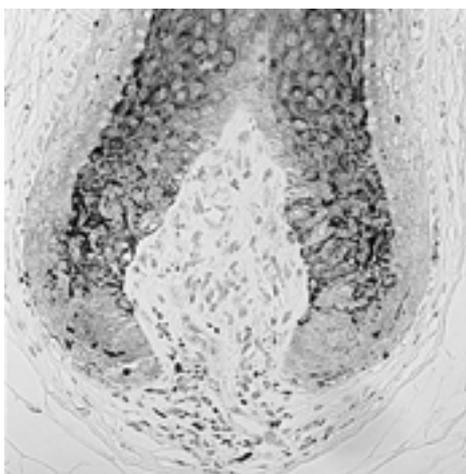

Fig.2. Immunohistochemical detection of TRs in dermal papilla cells in the hair bulb. Nuclear staining was not detected in hair matrix cells, although cytoplasmic staining was observed. Dark pigment in the matrix represents melanin granules (x 120).

We also examined TRs expression in cultured ORSCs, DPCs, EKs, and DFs by indirect immunofluorescence using TR α 1 (C4). All these cells showed clear nuclear fluorescence with the antibody (Fig.6), but none with normal mouse IgG (data not shown).

We next examined the effect of L-T₃ on the proliferation of ORSCs, DPCs, EKs, and DFs. L-T₃ at concentrations of 2 x 10⁻¹⁰ M and 2 x 10⁻⁹ M significantly stimulated the proliferation of all four types of cells (Fig.7). On the other hand, an inactive form of triiodothyronine, rT₃, had no proliferative effect on any type of cells at a concentration of 2 x 10⁻⁹ M (Fig.7). The effect of L-T₃ was also found at a lower concentration of 2 x 10⁻¹¹ M in DFs and EKs. However, DPCs and ORSCs showed little effect on proliferation at the lower concentration of 2 x 10⁻¹¹ M.

DISCUSSION

There is clinical evidence that thyroid hormones have effects on hair growth (1). However, the mechanism by which the hormones exert the effects on hairs is still poorly understood. In the present study, we immunohistochemically demonstrated the presence of TRs in the cells related with hair follicles such as ORSCs, DPCs, fibrous sheath cells, arrector pili muscle cell and sebaceous gland cells, which provides evidence that these cells are target cells

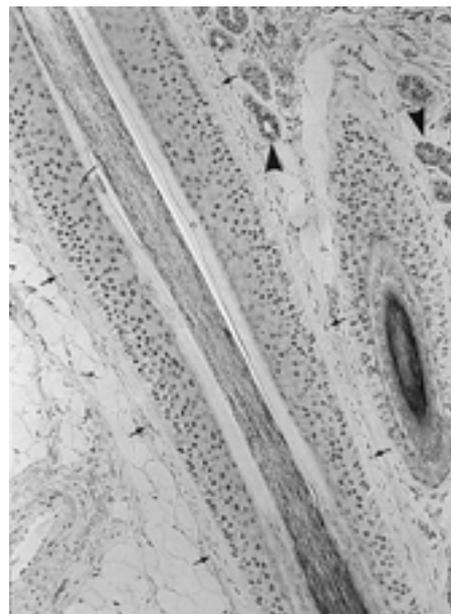

Fig.3. Immunohistochemical localization of TRs in human hair follicles. TRs were found in ORSCs, fibrous sheath cells (arrows), and ductal and secretory cells of eccrine sweat glands (arrowheads) (x 30).

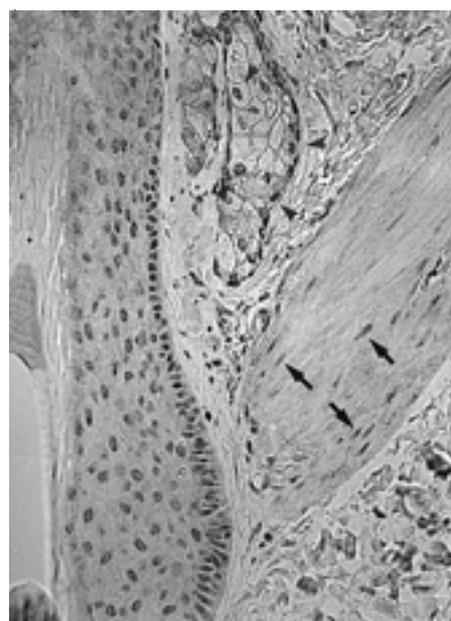

Fig.4. Higher magnification of a hair follicle around the bulge area. Immunoreactivity was detected in the nuclei of hair arrector smooth muscle cells (arrows) and sebaceous gland cells (arrowheads) (x 60).

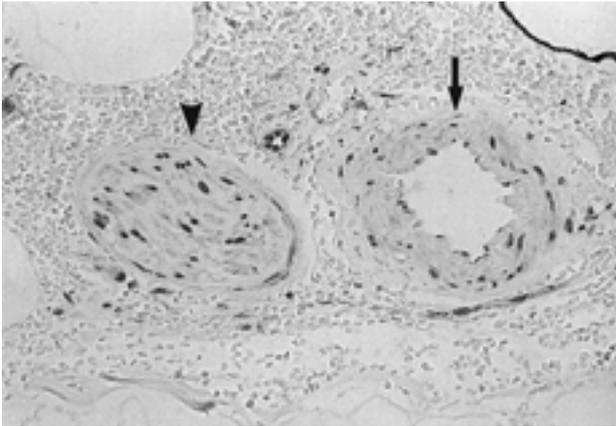

Fig.5. TR immunoreactivity was also found in endothelial and smooth muscle cells of blood vessels (arrow) and schwann cells (arrowhead) (x30).

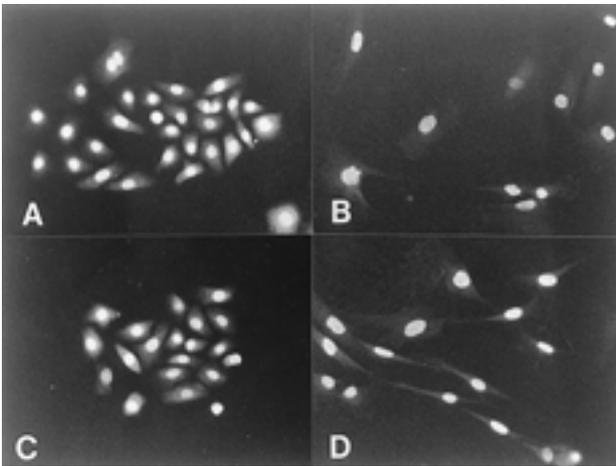

Fig.6. Immunofluorescent staining of TRs in cultured cells. Nuclear fluorescence was detected in all four types of cells examined: (A) ORSCs, (B) DPCs, (C) EKs, (D) DFs (x60, FITC).

for thyroid hormone.

We also showed the presence of TRs in cultured ORSCs, DPCs, EKs and DFs, and then confirmed significant effect of exogenous L-T₃ on the proliferation of all four types of cells at a physiological concentration in vitro, although there was variation at the rate of proliferation among the types of cells used. These data indicate the presence of functional TRs in cultured ORSCs and DPCs. Thyroid hormone, therefore, might have a direct effect on the growth of hair follicles via its receptors.

Two distinct but related genes of TRs, which encode TR α and TR β , have been identified so far and each gene produces multiple isoforms of TR by alternative splicing (14). The amino acid sequences in the carboxy terminal of TR show significant homology between TR α 1 and TR β 1 (14). Although TR α 1 (C4), used in the present study was raised against a peptide within the carboxy terminus of human TR α 1 isoform, little information was available about the cross reaction of the antibody with other isoforms. Since the presence of TR α 1 and TR β 1 isoforms in human skin and cultured keratinocytes were previously shown by RT-PCR (5), nuclear staining with the antibody

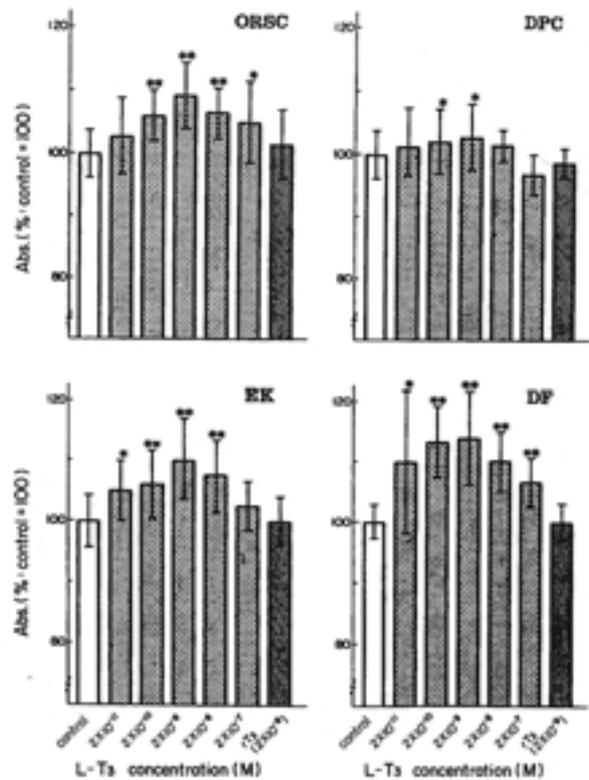

Fig.7. Effect of L-T₃ on cell proliferation. ORSCs, DPCs, EKs, and DFs were cultured for 3 days in the test medium supplemented with different concentrations of hormone, as described in Materials and Methods. The results are expressed as percentage of controls. The values are mean \pm SD of eight wells. Similar results were obtained in three separate experiments with three separate strains in each case. *P<0.05, **P<0.01 vs. the respective control.

in scalp skin and cultured cells in the present study might suggest the presence of both TR α 1 and TR β 1 isoforms. However, which isoform(s) of TR is/are expressed in hair follicles remains to be determined.

Freinkel et al. (2) observed failure or delay in the resumption of anagen in hypothyroid patients leading to an increase in the number of telogen hairs and demonstrated that hair changes in hypothyroidism were due to suppression of hair growth. Moreover, in hyperthyroidism hairs become fine and soft. In this study, we found that the growth of all cell strains tested was stimulated by L-T₃ dose-dependently up to 2x10⁻⁹ M, after which a dose-dependent decrease in proliferation was observed. The maximum stimulation was observed at a serum concentration of 2x10⁻⁹ M. DPCs responded to L-T₃ at a lesser extent than ORSCs in vitro, which appears to be due to the different amount of TRs expressed in each cell type (11). In this study we evaluated for cell proliferation using a colorimetric method (WST-1 assay). It should be noted that the WST-1 signal is directly correlated with the capacity of mitochondrial enzymes of viable cells to convert WST-1 tetrasolium salt into WST-1 formazan (13). So there is a possibility that the increase of the WST-1 signal is due to the stimulated mitochondrial enzymatic activity by L-T₃. However, because other studies using similar colorimetric method such as MTT assay have shown the close correlation between the MTT signal and cell numbers (15) or [³H] thymidine incorporation in

the cells (16), the WST-1 signal seen here may reflect the cell number and metabolic activity. Thus it can be concluded that L-T₃, at concentrations lower or higher than the serum level is not appropriate to promote the proliferation and/or metabolism of hair follicle cells, and this can be directly correlated with the changes of hair seen in both hypo- and hyperthyroidism. Our observations is consistent with previous report that the epidermal proliferation is affected by triiodothyronine (17). However, not all patients with hypo- and hyperthyroidism show hair changes. It is likely that the magnitude of the effect of thyroid hormone on hair growth is variable and its expression may be influenced by local factors and/or other hormones (2, 18).

On the other hand, no nuclear TRs were detected immunohistochemically in hair matrix cells, though the cytoplasm were stained. A possible reason of the failure to detect TRs in matrix cells could be that hair matrix cells actually lack TRs. If so, growth effects of thyroid hormone might be mediated through DPCs, because it has been demonstrated using the co-culture system that DPCs secrete soluble mitogenic substances for epithelial cells (19). This type of action pathway was proposed and confirmed in the case of androgenic action in androgen-dependent hair follicles such as beard and mustache (20). Interestingly, in the hair follicles, androgen receptors were not detected immunohistochemically in the hair matrix cells though ORSCs showed clear expression (21, 22). We also had difficulties in judging nuclear staining of hair matrix cells because of the presence of large amount of melanin pigment and of the dense staining (cross reaction) of cytoplasm. Furthermore, culture of pure hair matrix cells has not been possible so far, therefore, we can not confirm the existence of TRs in cultured cells in vitro. Immunohistochemically TRs were also detected both in sebaceous gland cells, and duct as well as secretory cells of sweat glands. Altered secretion of sweat and sebaceous glands has previously been reported both in hypo- and hyperthyroidism (23, 24). Our findings confirm that thyroid hormone has certain effects on both the glands via TRs.

In conclusion, using a immunohistochemical method, we have demonstrated TRs distribution in human hair follicle as well as in human skin. Through these receptors, thyroid hormone can exert a direct effect on hair follicles. The presence of TRs in a variety of cell types in the skin reflects the multiple effects of thyroid hormone on the skin, although the expression of TRs somewhat differed in different types of cells.

ACKNOWLEDGMENTS

The skillful technical assistance of Y. Kubo, M. Fujimoto, H. Takeichi, K. Fujimoto and T. Hatayama are gratefully acknowledged. This work was supported in part by a grant-in-aid from the Ministry of Education, Science and Culture, Japan. M.K. Ahsan was a recipient of Japanese Government Scholarship to carry out his doctoral course at the Department of Dermatology, The University of

Tokushima School of Medicine.

REFERENCES

1. Freinkel RK, Freinkel N : Cutaneous manifestations of endocrine disorders. In : Fitzpatrick TB, Eisen AZ, Wolf K, Freedberg IM, Austin KF, eds. *Dermatology in General Medicine* 3rd ed., Vol.2. McGraw-Hill Book Company, New York, 1987, pp.2064-2081
2. Freinkel RK, Freinkel N : Hair growth and alopecia in hypothyroidism. *Arch Dermatol* 106 : 349-352, 1972
3. Oppenheimer JH : Thyroid hormone action at the cellular level. *Science* 203 : 971-979, 1979
4. Oppenheimer JH, Schwartz HL, Mariash CN, Kinlaw WB, Wong NC, Freake HC : Advances in our understanding of thyroid hormone action at the cellular level. *Endocr Rev* 8 : 288-308, 1987
5. Torma H, Rollman O, Vahlquist A : Detection of mRNA transcripts for retinoic acid, vitamin D₃, and thyroid hormone (c-erb-A) nuclear receptors in human skin using reverse transcription and polymerase chain reaction. *Acta Derm Venereol (Stockh)* 73 : 102-107, 1993
6. Arase S, Katoh S, Sadamoto Y, Nakanishi H, Urano Y, Fujie K, Takeda K : Culture of human outer root sheath cells from plucked hair follicles in serum-free conditions. *J Dermatol Sci* 2 : 66-70, 1991
7. Nameda Y, Miyoshi H, Tsuchiya K, Nakaya Y, Arase S : Endotoxin-induced L-arginine pathway produces nitric oxide and modulates the Ca²⁺-activated K⁺ channel in cultured human dermal papilla cells. *J Invest Dermatol* 106 : 342-345, 1996
8. Fujie T, Shikiji T, Uchida N, Urano Y, Arase S : Culture of cells derived from the human sebaceous gland under serum-free conditions without a biological feeder layer or specific matrices. *Arch Derm Res* 288 : 703-708, 1996
9. Shi SR, Key ME, Kalra KL : Antigen retrieval in formalin-fixed, paraffin-embedded tissues : an enhancement method for immunohistochemical staining based on microwave oven heating of tissue sections. *J Histochem Cytochem* 39 : 741-748, 1991
10. Macchia E, Nakai A, Janiga A, Sakurai A, Fisfalen ME, Gardner P, Soltani K, DeGroot LJ : Characterization of site-specific polyclonal antibodies to c-erbA peptides recognizing human thyroid hormone receptors alpha1, alpha 2, and beta and native 3, 5, 3'-triiodothyronine receptor, and study of tissue distribution of the antigen. *Endocrinology* 126 : 3232-3239, 1990
11. Oppenheimer JH, Schwartz HL, Surks MI : Tissue differences in the concentration of triiodothyronine nuclear binding sites in the rat : liver, kidney, pituitary, heart, brain, spleen and testis. *Endocrinology* 95 : 897-903, 1974
12. Hanley K, Rassner U, Elias PM, Williams ML, Feingold KR : Epidermal barrier ontogenesis : maturation in serum-free media and acceleration by glucocorticoids and thyroid hormone but not selected growth factors. *J Invest Dermatol* 106 : 404-411, 1996

13. Ishiyama M, Tominaga H, Shiga M : Novel cell proliferation and cytotoxicity assays using a tetrazolium salt that produces a water-soluble formazan dye. *In vitro Toxicol* 8 : 187-190, 1995
14. Lazar MA : Thyroid hormone receptors : multiple forms, multiple possibilities. *Endocr Rev* 14 : 184-193, 1993
15. Kitagawa S, Obata T, Willingham MC, Cheng SY : Thyroid hormone action : induction of morphological changes and stimulation of cell growth in rat pituitary tumor GH3 cells. *Endocrinology* 120 : 2591-2596, 1987
16. DeFesi CR, Fels EC, Surks-MI : L-Triiodothyronine (T3) stimulates growth of cultured GC cells by action early in the G1 period : evidence for mediation by the nuclear T3 receptor. *Endocrinology* 116 : 2062-2069, 1985
17. Holt PJA : In vitro responses of the epidermis to triiodothyronine. *J Invest Dermatol* 71 : 202-204, 1978
18. Yap N, Yu CL, Cheng SY : Modulation of the transcriptional activity of thyroid hormone receptors by the tumor suppressor p53. *Proc Natl Acad Sci* 93 : 4273-4277, 1996
19. Limat A, Hunziker T, Waelti ER, Inaebnit SP, Wiesmann U, Braathen LR : Soluble factors from human hair papilla cells and dermal fibroblasts dramatically increase the clonal growth of outer root sheath cells. *Arch Dermatol Res* 285 : 205-210, 1993
20. Itami S, Kurata S, Sonoda T, Takayasu S : Interaction between dermal papilla cells and follicular epithelial cells in vitro : effect of androgen. *Br J Dermatol* 132 : 527-32, 1995
21. Choudhry R, Hodgins MB, Van der Kwast TH, Brinkmann AO, Boersma WJ : Localization of androgen receptors in human skin by immuno-histochemistry : implications for the hormonal regulation of hair growth, sebaceous glands and sweat glands. *J Endocrinol* 133 : 467-675, 1992
22. Bläuer M, Vaalasti A, Pauli SL, Ylikomi T, Joensuu T, Tuohimaa P : Location of androgen receptor in human skin. *J Invest Dermatol* 97 : 264-268, 1991
23. Goolmali SK : Thyroid disease and sebaceous gland function. *Br Med J* 1 : 432-433, 1976
24. Lang PC : Cutaneous manifestations of thyroid disease. *Cutis* 21 : 862-865, 1978

Relationship of receptor affinity to the modulation of thyroid hormone nuclear receptor levels and growth hormone synthesis by L-triiodothyronine and iodothyronine analogues in cultured GH1 cells. H H Samuels, F Stanley, and J Casanova. Find articles by Samuels, H. in: JCI | PubMed | Google Scholar. Find articles by Stanley, F. in: JCI | PubMed | Google Scholar. Find articles by Casanova, J. in: JCI | PubMed | Google Scholar. With the exception of D-T3, the relative affinity of iodothyronine was identical for the receptor using intact cells in serum-free media, or isolated GH1 cell nuclei in vitro. The apparent receptor affinity of D-T3 with intact cells was 5.5-fold lower than with isolated nuclei, which suggests a decrease in cell entry of D-T3 relative to the other iodothyronines.

Immunohistochemical localization of thyroid hormone nuclear receptors in human hair follicles and in vitro effect of L-triiodothyronine on cultured cells of hair follicles and skin MK Ahsan et al. J Med Invest 1998. Thyroid hormone receptor beta1 is expressed in the human hair follicle N Billoni et al. Br J Dermatol 2000. Thyroid hormone and hair growth AG Messenger et al. Br J Dermatol 2000. Thyroid hormones directly alter human hair follicle functions: anagen prolongation and stimulation of both hair matrix keratinocyte proliferation and hair pigmentation N van Beek et al. J Clin Endocrinol M. K. Ahsan, Y. Urano, S. Kato, H. Oura, and S. Arase, Immunohistochemical localization of thyroid hormone nuclear receptors in human hair follicles and in vitro effect of L-triiodothyronine on cultured cells of hair follicles and skin, Journal of Medical Investigation, vol. 44, no. 3-4, pp. 179-184, 1998. has been cited by the following article: TITLE: Thyroid Hormone and Wound Healing. AUTHORS: Joshua D. Safer. JOURNAL NAME: Journal of Thyroid Research DOI: 10.1155/2013/124538 Sep 16, 2014. ABSTRACT: Although thyroid hormone is one of the most potent stimulators of growth and metabolic rat